

ESWT for Lick granuloma in dogs

8 year old Lab Mix breed dog

Lick granuloma left carpal region

Duration 2 years duration

Treated 3 times

9/20/05

10/14/05

10/25/05

1500 pulses 0.1 mJ/mm² with 15 mm delay

Dog was lightly sedated for treatment.

Pictures are from each treatment time respectively.



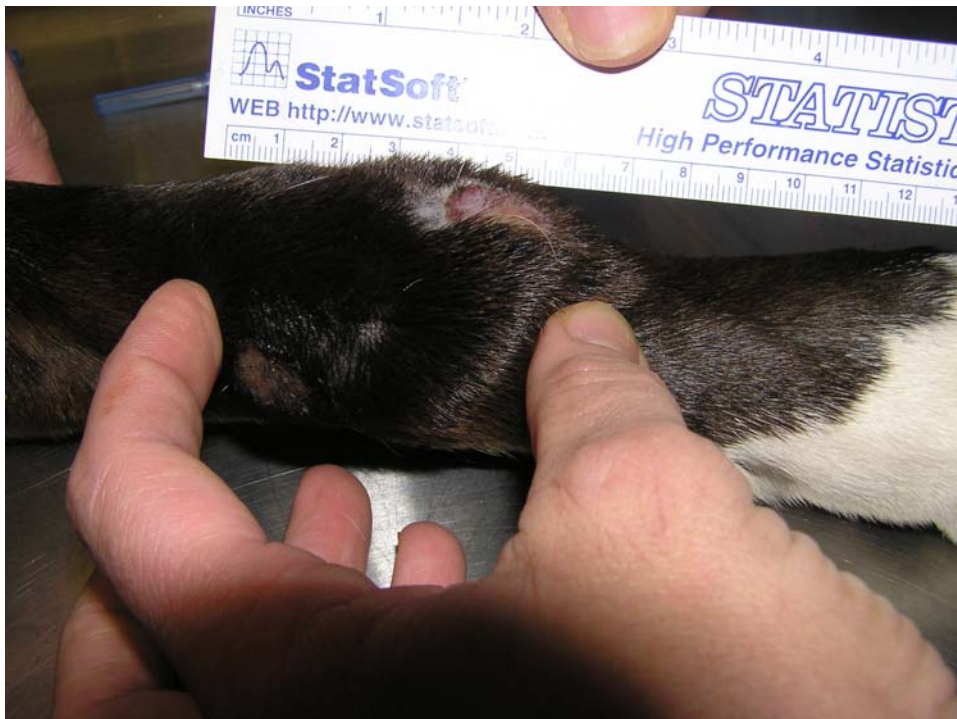

Picture # 1

9/20/05



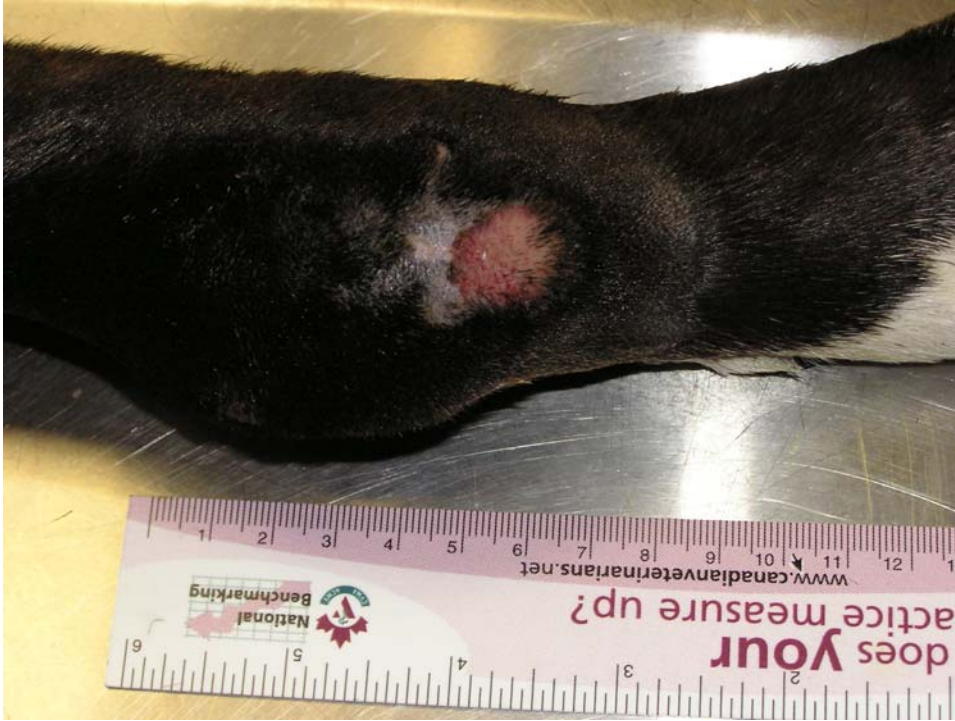

Picture # 2

10/14/05



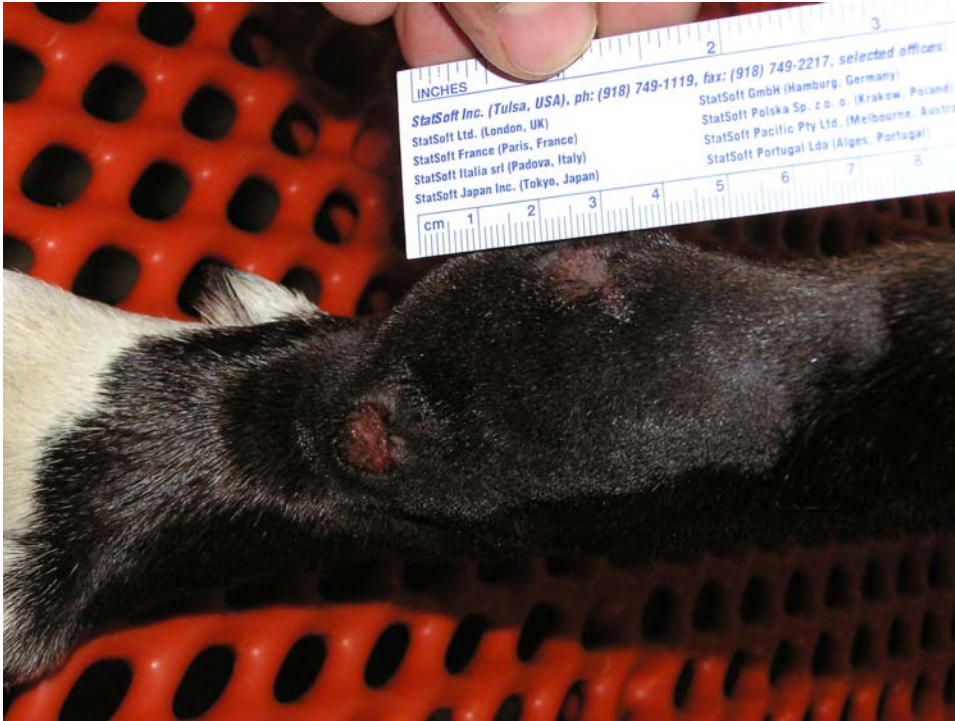

Picture # 3

10/20/05